9th Annual Primary Care Update on Urgent Care and Emergency Medicine Conference

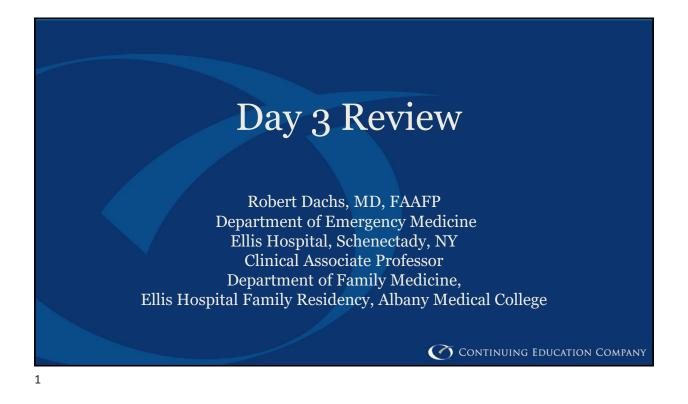

HIV Cases That Arrive in the ED and UC Dr. Gandhi

- Long-acting anti-retroviral therapy is a BIG Win!
- PReP there are options...
 - coming soon: long-acting therapy
- Consider adding statin in low-moderate ASCVD + HIV

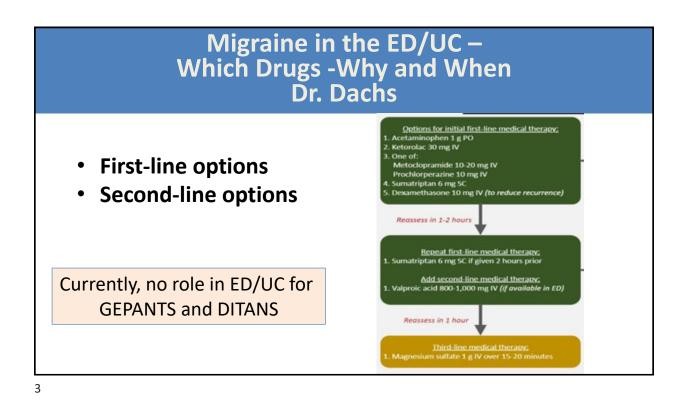

Covid-19 Update – A Discussion Dr. Dachs and Dr. Gandhi

- Current status Snapshot
- Vaccine update improved outcomes in at risk patients
- Testing at home, repeat increases sensitivity
- Therapies antivirals decrease:
 - 1) Hospitalization and death in at-risk patients
 - 2) Decrease duration of symptoms approx. 1 day
- Long Covid
 - vaccination and antivirals decrease risk

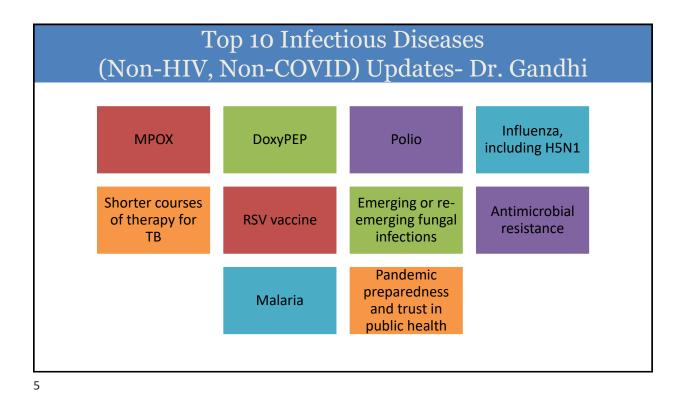

Common Eye Emergencies: Dr. Bloch

- Periorbital vs Orbital cellulitis
- Ocular foreign bodies
- Retinal detachment vs. posterior vitreous detachment
- Corneal abrasions vs corneal ulcers
- · Herpes simplex keratitis vs. herpes zoster keratitis
- Trauma: orbital floor fx, hyphema, traumatic iritis
- Conjunctivitis
- Chemical burns